

DIARADA 2 X CHACCO BLUE

APPENDIX 4: Protocol – Health Certificate

Document 2: Examination of the mare (surrogate mother and biological mother)

Biological mare / Surrogate mare (circle the right condition)

Name: Joëlle Feb
 Studbook: Treleur Français
 Date of birth: 01-06-2019
 Passport N°: 19303458 E
 Size: 161 cm

N° of transponder: 250258500233331
 Last worming:
 Flu Vaccination, last reminder: 10-11-2023
 Rhinopneumonia vaccination: 23-10-2023
 Location: Oleggio (NO)

General clinical examination:

Character and behaviour :	☒ Normal	Reserved	Abnormal
General health :	☒ Normal	Reserved	Abnormal
Redhibitory defects :	☒ Normal	Reserved	Abnormal
Rectal temperature :	☒ Normal	Reserved	Abnormal
Cutaneous examination (scars, sarcoid?)	☒ Normal	Reserved	Abnormal
Ophthalmological examination	☒ Normal	Reserved	Abnormal
Presence or suspicion of uveitis?	☒ No	Yes	
Sensory system (vision, vigilance, reflexes, balance)	☒ Normal	Reserved	Abnormal
Signs of lameness?	☒ No	Yes – degree/5	
Examination of mucous membranes	☒ Normal	Reserved	Abnormal
Mouth and set of teeth – wolf tooth?	☒ No	Yes	
Digestive auscultation	☒ Normal	Reserved	Abnormal
Vascular routes examination	☒ Normal	Reserved	Abnormal
Cardiac auscultation	☒ Normal	Reserved	Abnormal
Presence or suspicions of cardiac breath?	☒ No	Yes – degree/5	
Lung auscultation	☒ Normal	Reserved	Abnormal
Presence or suspicion of emphysema ?	☒ No	Yes – degree/5	
External reproductive organ	☒ Normal	Reserved	Abnormal
Morphology	☒ Normal	Reserved	Abnormal
Symmetries	☒ Normal	Reserved	Abnormal
Balances	☒ Normal	Reserved	Abnormal
Imperfections and defects	☒ Normal	Reserved	Abnormal
Tendons and ligaments aspects	☒ Normal	Reserved	Abnormal
Track of tendinitis or former desmitis?	☒ No	Yes	

Few Rhagades
on the left
hind legs & pastern

Dot. GIOVANNI BANZENIGO
-VA444
Tel. +39 347 4849140

Feet and horseshoes	☒ Normal	☐ Reserved	☐ Abnormal
Vertebral axis: conformation and manipulation	☒ Normal	☐ Reserved	☐ Abnormal
Presence or suspicion of dorsalgia?	☒ No	☐ Yes	

General examination conclusion:

The surrogate mare is in good general condition.

In a case of a mare in foal:

Is the mare pregnant?

☒ Yes ☐ No

Termin date: 28-02-2024

In foal to (name of the Sire): embryo Chacco Blue x Diarada 2

Udder examination ☒ Normal ☐ Reserved ☐ Abnormal

Movement of the foal by palpation ☒ Normal ☐ Reserved ☐ Abnormal

Absence of twin gestation ☒ Yes ☐ No

Surgical history on the reproductive system:

Vulvoplastie ☐ Yes ☒ No

Conclusion: Gestation at risk: ☐ Yes ☒ No

I undersigned Dr. Giovanni Panzenigo, have realised an echography of the mare (name of the mare) Jelika Fab and confirm her good pregnancy of at least 45 days.

In the case of an empty mare or maiden:

Vulva examination ☐ Normal ☐ Abnormal

Vulvoplastie ☐ Yes ☐ No

Ovaries examination ☐ Normal ☐ Abnormal

Womb examination ☐ Normal ☐ Abnormal

Conclusion: Reproductive capacity: ☐ Yes ☐ No

Made in: Reggio (ab) Italy

Date: 25-11-2023

Signature and stamp of the veterinarian + initial on each page:

 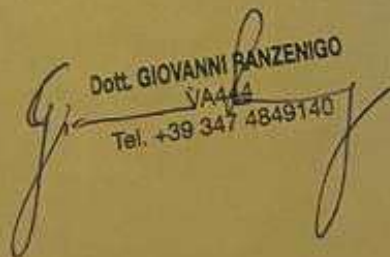 Dott. GIOVANNI PANZENIGO
VA444
Tel. +39 347 4849140