

APPENDIX 4: Protocol – Health Certificate

Document 2: Examination of the mare (surrogate mother and biological mother)

Biological mare / Surrogate mare (circle the right condition)

Name: JAYA DIATSO
 Studbook: FRANCOTROTTER
 Date of birth: 07/04/2019
 Passport N°: 13323537E
 Size: MEDIUM

N° of transponder: 250259806267497
 Last worming: 24/06/2023
 Flu Vaccination, last reminder: 13/06/23
 Rhinopneumonia vaccination: 13/12/23
 Location: PERUGIA

General clinical examination:

Character and behaviour :	☒ Normal	☐ Reserved	☐ Abnormal
General health :	☒ Normal	☐ Reserved	☐ Abnormal
Redhibitory defects :	☒ Normal	☐ Reserved	☐ Abnormal
Rectal temperature :	☒ Normal	☐ Reserved	☐ Abnormal
Cutaneous examination (scars, sarcoid?)	☒ Normal	☐ Reserved	☐ Abnormal
Ophthalmological examination	☒ Normal	☐ Reserved	☐ Abnormal
Presence or suspicion of uveitis?	☒ No	☐ Yes	
Sensory system (vision, vigilance, reflexes, balance)	☒ Normal	☐ Reserved	☐ Abnormal
Signs of lameness?	☒ No	☐ Yes – degree/5	
Examination of mucous membranes	☒ Normal	☐ Reserved	☐ Abnormal
Mouth and set of teeth – wolf tooth?	☒ No	☐ Yes	
Digestive auscultation	☒ Normal	☐ Reserved	☐ Abnormal
Vascular routes examination	☒ Normal	☐ Reserved	☐ Abnormal
Cardiac auscultation	☒ Normal	☐ Reserved	☐ Abnormal
Presence or suspicions of cardiac breath?	☒ No	☐ Yes – degree/5	
Lung auscultation	☒ Normal	☐ Reserved	☐ Abnormal
Presence or suspicion of emphysema ?	☒ No	☐ Yes – degree/5	
External reproductive organ	☒ Normal	☐ Reserved	☐ Abnormal
Morphology	☒ Normal	☐ Reserved	☐ Abnormal
Symmetries	☒ Normal	☐ Reserved	☐ Abnormal
Balances	☒ Normal	☐ Reserved	☐ Abnormal
Imperfections and defects	☒ Normal	☐ Reserved	☐ Abnormal
Tendons and ligaments aspects	☒ Normal	☐ Reserved	☐ Abnormal
Track of tendinitis or former desmitis?	☒ No	☐ Yes	

Dr.ssa SIMONA ORVIETO
 MEDICO VETERINARIO

Loc. Firenzuola Campagna 36
 Acquasparta (TR)

ISCR. ORD. P. S. N° 1055 - ASL TR N° 2

P.I. 02643320548 - C.F. RVTSMN76C53G478R

JAYA D'ATSO

Feet and horseshoes	☒ Normal	☐ Reserved	☐ Abnormal
Vertebral axis: conformation and manipulation	☒ Normal	☐ Reserved	☐ Abnormal
Presence or suspicion of dorsalgia?	☒ No	☐ Yes	

General examination conclusion:

In a case of a mare in foal:

Is the mare pregnant?

☒ Yes

☐ No

Termin date:

13/06/2024

In foal to (name of the Sire):

WMANO X CATAPULTE

EMBRYO
SEXED FEMALE

Udder examination

☒ Normal

☐ Reserved

☐ Abnormal

Movement of the foal by palpation

☒ Normal

☐ Reserved

☐ Abnormal

Absence of twin gestation

☒ Yes

☐ No

Surgical history on the reproductive system:

Vulvoplastie

☐ Yes

☒ No

Conclusion: Gestation at risk:

☐ Yes

☒ No

I undersigned Dr SIMONA ORVIETO, have realised an echography of the mare (name of the mare) JAYA D'ATSO and confirm her good pregnancy of at least 45 days.

In the case of an empty mare or maiden:

Vulva examination	☒ Normal	☐ Abnormal
Vulvoplastie	☐ Yes	☒ No
Ovaries examination	☒ Normal	☐ Abnormal
Womb examination	☒ Normal	☐ Abnormal

Conclusion: Reproductive capacity:

☐ Yes

☒ No

Made in: PERUGIA

Date: 22/01/2024

Signature and stamp of the veterinarian + initial on each page:


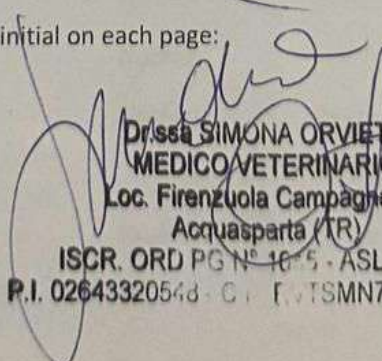

Dr.ssa SIMONA ORVIETO
MEDICO VETERINARIO
Loc. Firenzuola Campagna 36
Acquasparta (TR)
ISCR. ORD PG N° 10/5 - ASL TR N°2
P.I. 02643320548 - C.F. TSMN76C53G478R