

Mercyhealth Continuing Education

June 2022 – Protocol Updates Wisconsin

Name _____ Level _____ Agency _____

ALL PROVIDERS

1. A patient weighs 220 pounds. What is the appropriate dose of acetaminophen?
 - a. 800 mg
 - b. 1000 mg
 - c. 1500 mg
 - d. 33000 mg
2. An adult patient is experiencing anaphylactic shock. What is the appropriate dose and route for epinephrine administration?
 - a. 0.3mg IM
 - b. 0.5mg IM
 - c. 0.5mg IV
 - d. 1mg IV
3. What is the appropriate dose for an albuterol sulfate metered dose inhaler for a patient experiencing an asthma attack?
 - a. 1 puff
 - b. 2 puffs
 - c. 4 puffs
 - d. 6 puffs
4. Your pediatric patient has pain and you intend to administer ibuprofen. She weighs 15 kg. What is the appropriate dose?
 - a. 100 mg
 - b. 150 mg
 - c. 200 mg
 - d. 400 mg
5. You should check a finger stick blood glucose in all cardiac arrests.
 - a. True
 - b. False

PARAMEDIC

6. Which of the following rhythms would benefit from a valsalva maneuver?



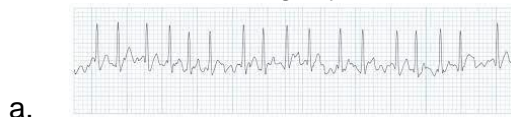

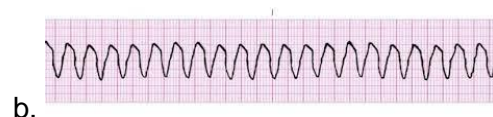

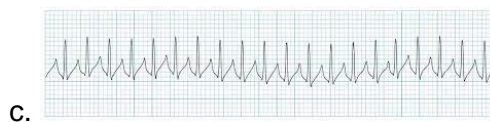

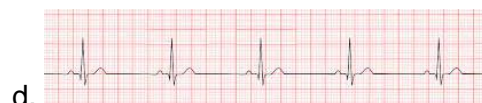

-
7. Your patient has a productive cough and generalized weakness. You suspect sepsis. Which of the following would indicate you should give a “Sepsis Alert” to the emergency department?
 - a. Temperature of 96.4F (35.8)
 - b. Blood Pressure 81/47
 - c. Heart rate 94
 - d. All of the above
 8. What is the total volume to be infused IV for the standard adult dose of ondansetron (zofran)?
 - a. 1 mL
 - b. 2 mL
 - c. 3 mL
 - d. 4 mL
 9. A patient in excited delirium weighs 165 lbs. What is the appropriate dose of ketamine?
 - a. 300 mg IM
 - b. 375 mg IM
 - c. 400 mg IM
 - d. 500 mg IM
 10. You suspect your patient has a developing tension pneumothorax. Where is the appropriate landmark to perform needle thoracostomy?
 - a. 2nd intercostal space, midclavicular line
 - b. 2nd intercostal space, anterior axillary line
 - c. 4th/5th intercostal space, anterior axillary line
 - d. 4th/5th intercostal space, mid-axillary line

I attest that I viewed the Mercyhealth Protocol Update Web X and I understand the 2022 Protocol Updates

Print name:

Signature:
