Clinical News Bulletin

Innovative Medical News

An AndraTec Publication

April 2015

Retrieval of a Dislocated Guidewire out of the Thoracoabdominal Aorta with the AndraTec Exeter Retrieval Snare

References: Dr. med. Alexander Massmann, MD, Saarland University Medical Center Clinic for Diagnostic and Interventional Radiology 66421 Homburg/Saar Germany

Case presentation:

A 73-year old patient with congestive heart disease underwent cardiac bypass surgery. Postoperatively, his serious cardiopulmonary status required insertion of an intra-arterial balloon pump. During cannulation of the right common femoral artery a sudden cardiac arrest demanded immediate cardiac resuscitation. After successful reanimation a guidewire was displaced into the thoracoabdominal aorta and left superficial femoral/popliteal artery (Fig.1, Fig.2, Fig.3)

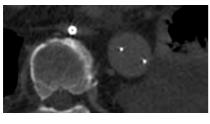

Fig. 1

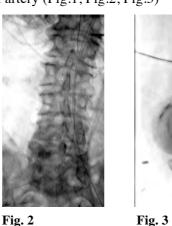

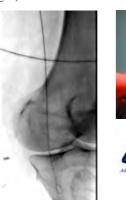

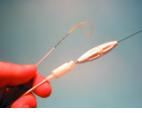



Intervention:

After cardiopulmonal stabilization the patient was transferred to the angiosuite. An 8F sheath was inserted in the right common iliac artery, and the dislocated guidewire was extracted by a **15 mm 4F Exeter Snare (AndraTec GmbH Germany)** (Fig. 4,5,6). The **Exeter Snare** is an easy to use and very steerable Retrieval Device. The displaced guidewire was securely grasped in the thoracoabdominal aorta. The grip of the **Exeter Snare** was excellent, which allowed a smooth and atraumatic retrieval out of the sheath (Fig. 6). Final X-Ray and angiography confirmed a complete extraction without any damage to the aorta or the pelvic arteries.

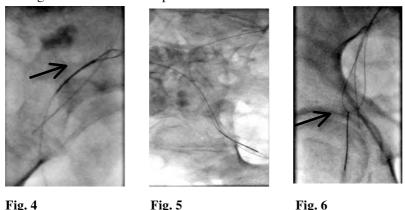

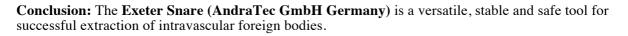

© AndraTec International • April 2015



AndraTec GmbH - Simmernerstr.70 - D-56075 Koblenz - ph: +49(0) 261 296 751 72 - fax: +49(0) 261 296 751 73 www.andratec.com